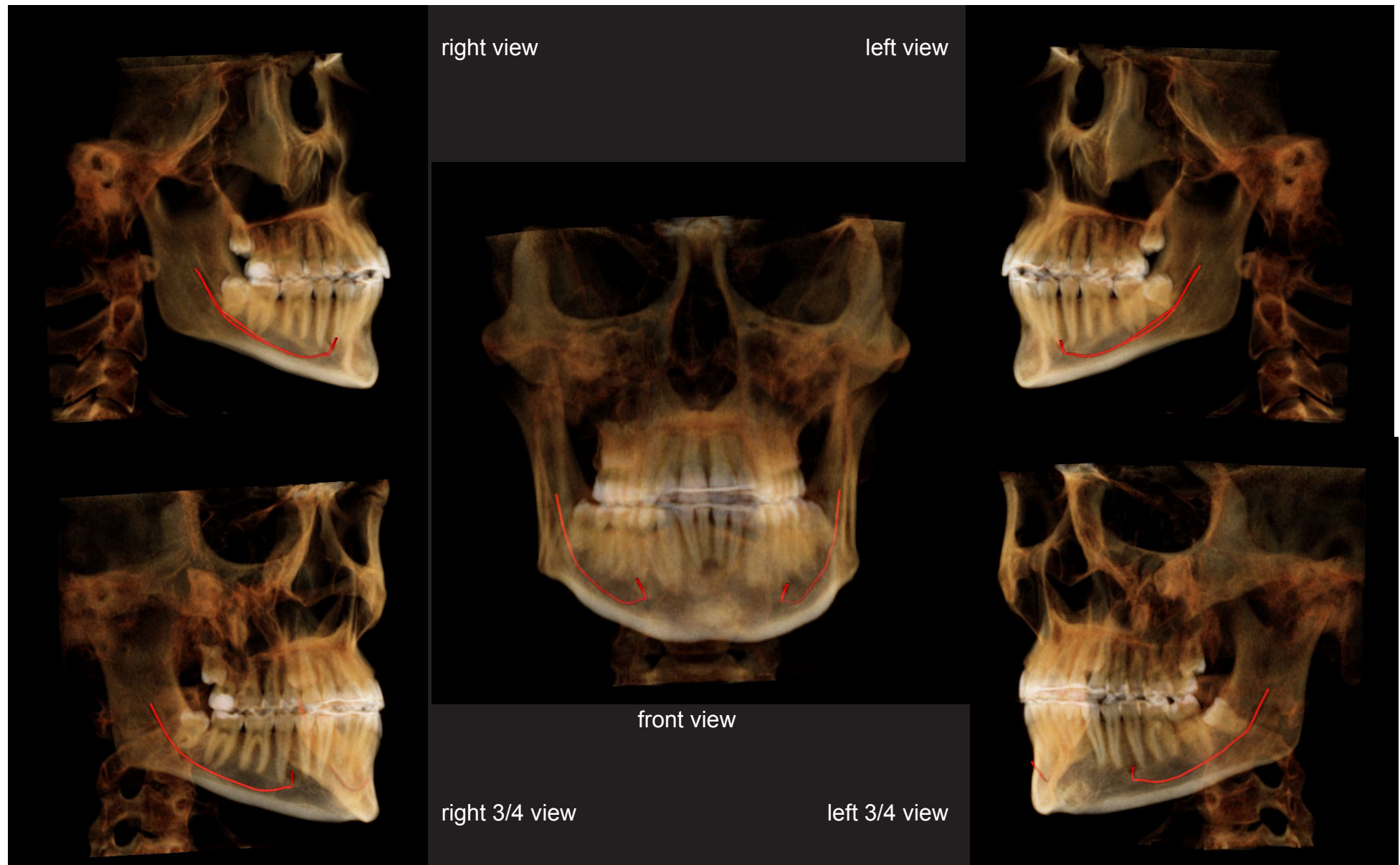




Panoramaansicht





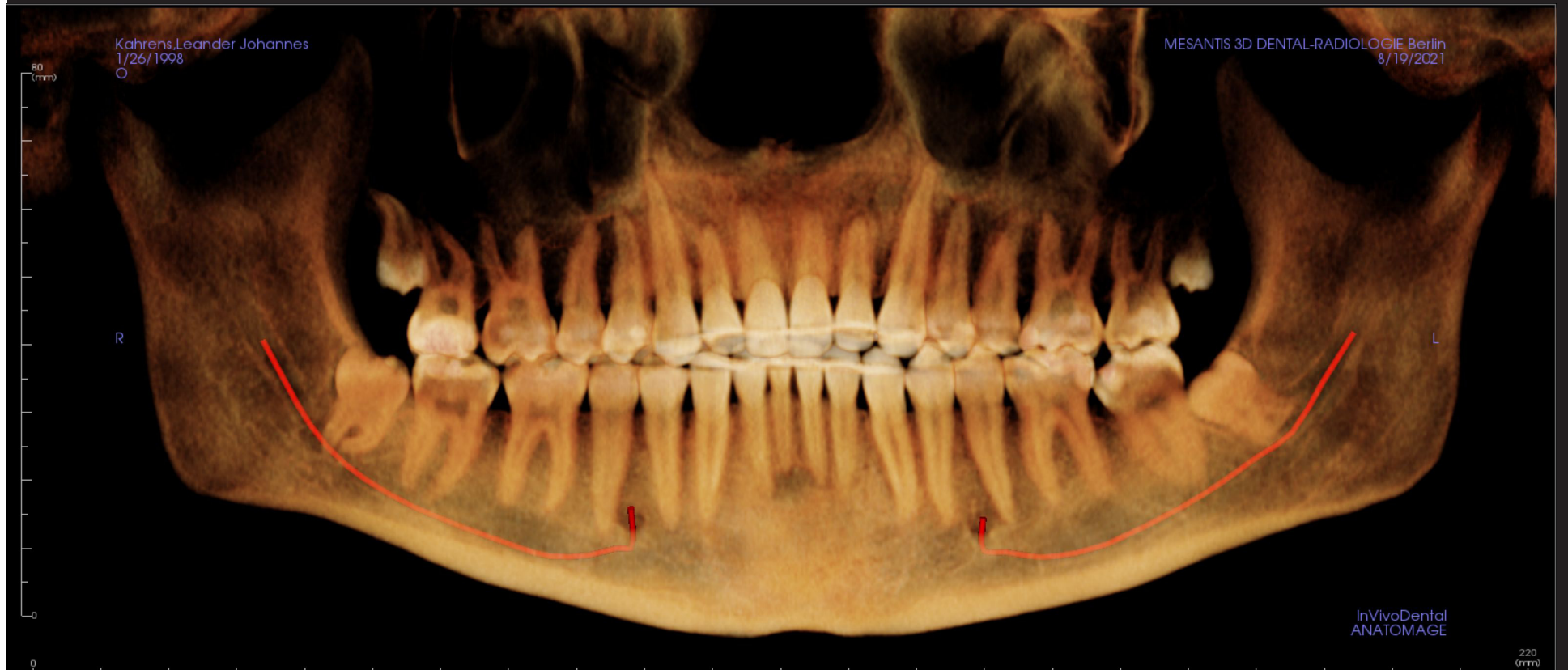

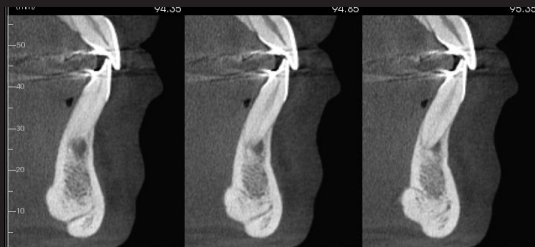

31



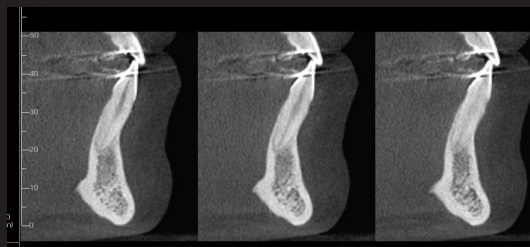

32



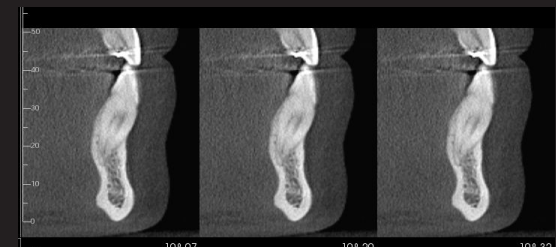

33



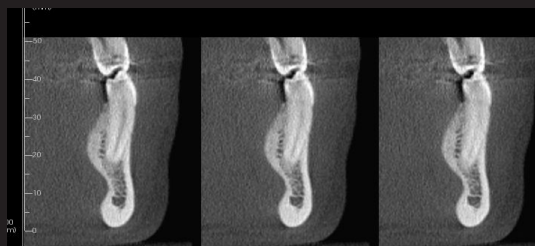

34



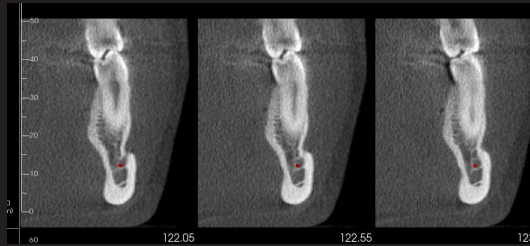

35



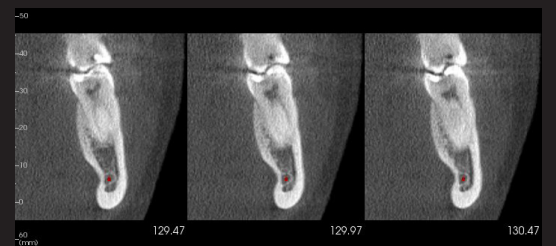

36



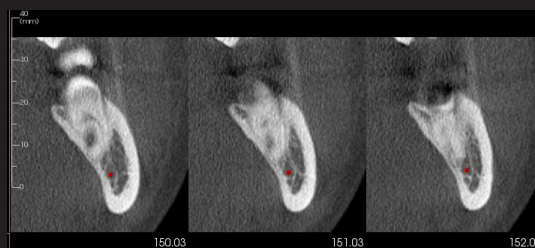

37



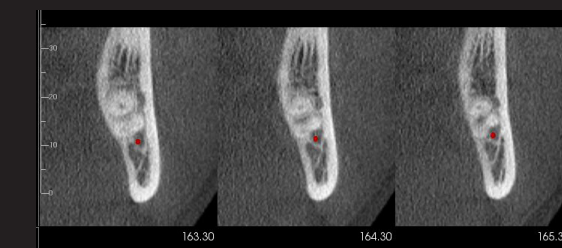

38



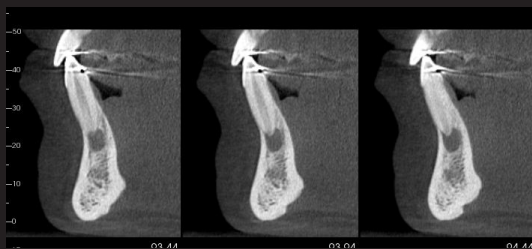

41



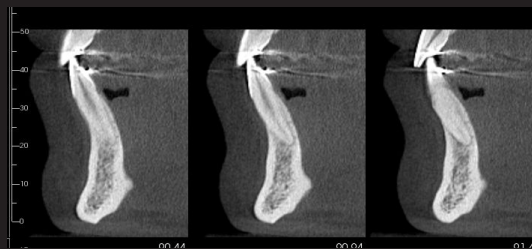

42



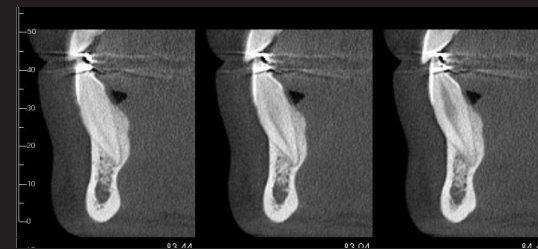

43



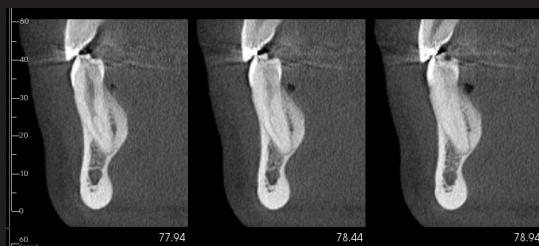

44



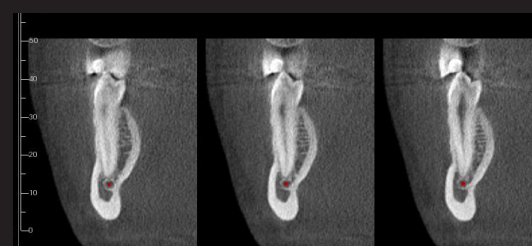

45



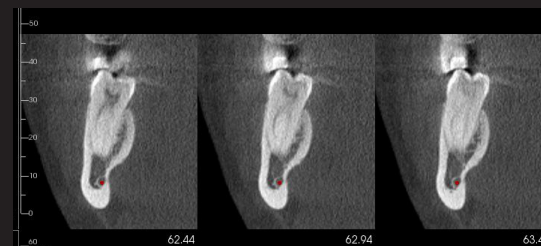

46



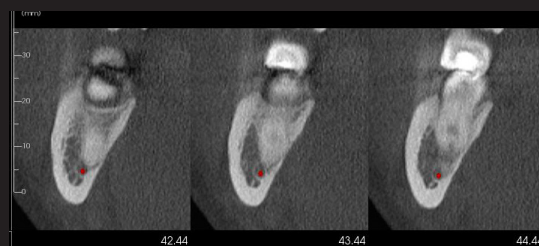

47



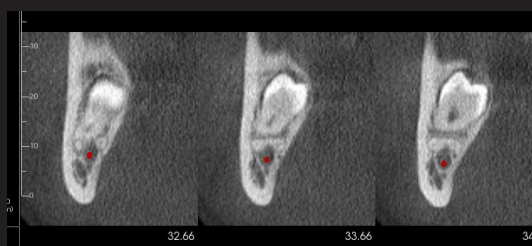

48

Soft & Bone Frontal

Kahrens, Leander Johannes
1/26/1998
O

MESANTIS 3D DENTAL-RADIOLOGIE Berlin
8/19/2021



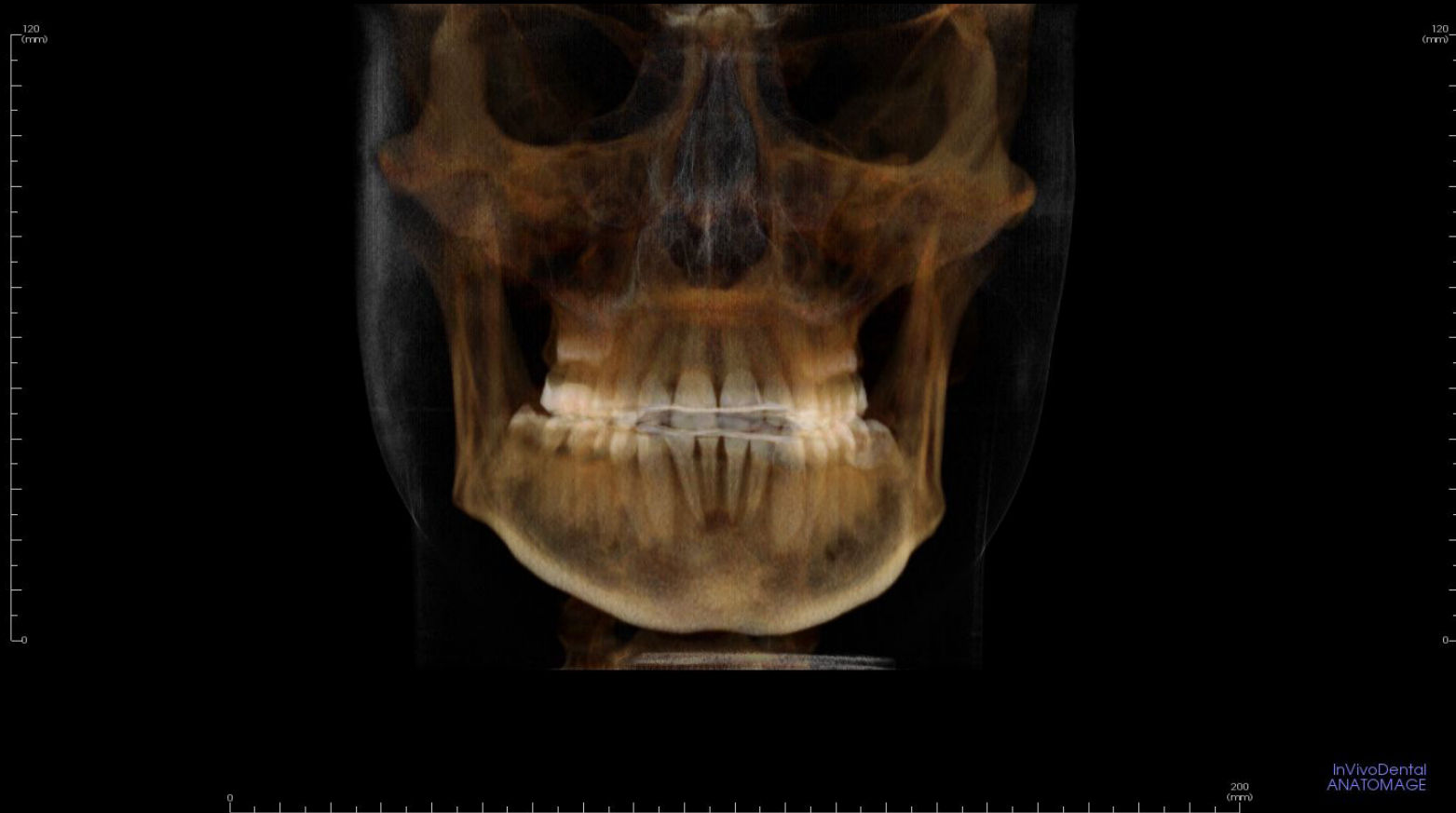

InVivoDental
ANATOMAGE

Soft & Bone Sagittal

Kahrens, Leander Johannes
1/26/1998
O

MESANTIS 3D DENTAL-RADIOLOGIE Berlin
8/19/2021

